Muscles of pharynx

Raphe pharyngis



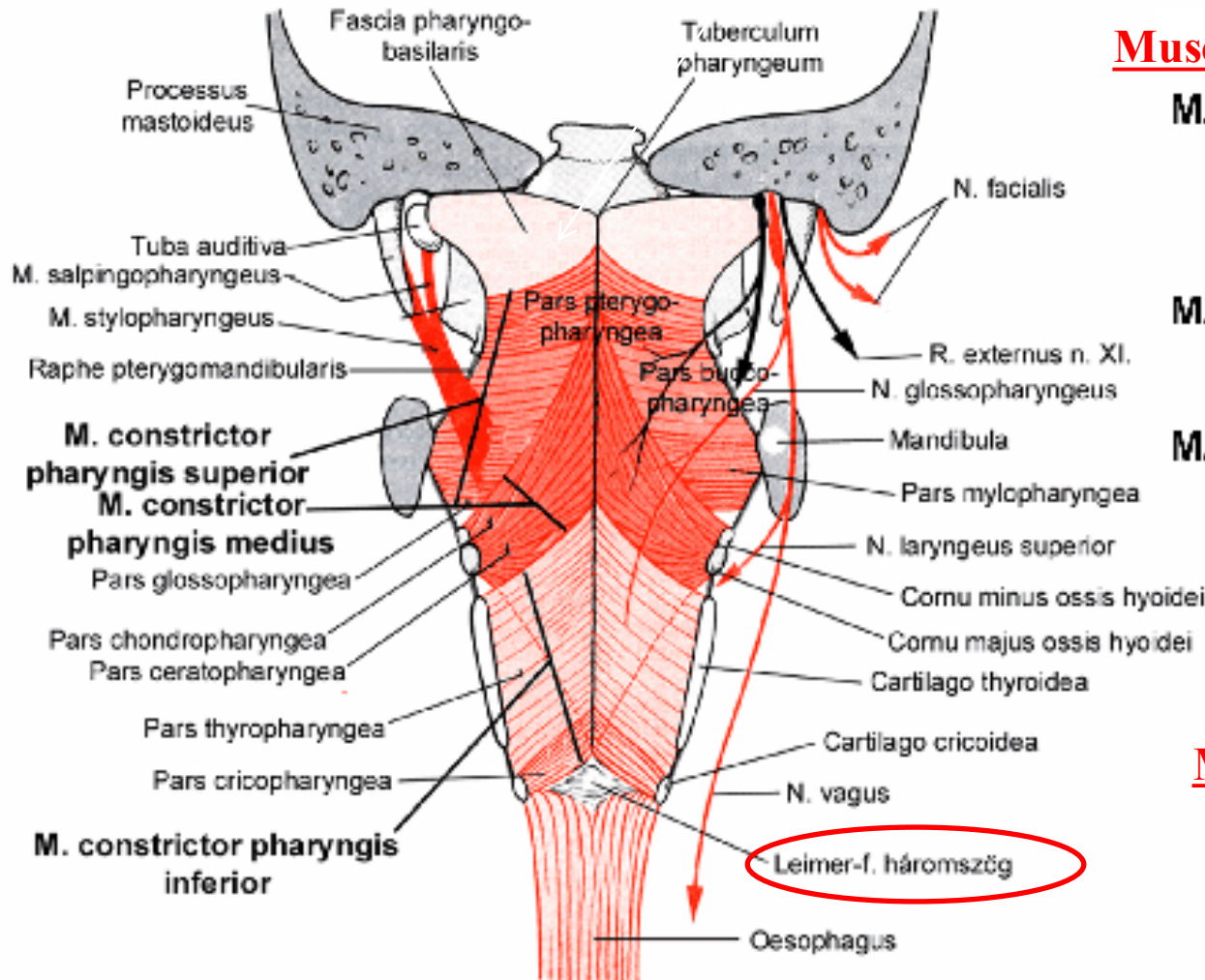

Musculi constrictores pharyngis

M. constrictor pharyngis superior:

1. pars pterygopalatina,
2. pars buccopharyngea,
3. pars mylopharyngea,
4. pars glossopharyngea;

M. constrictor pharyngis medius:

1. pars chondropharyngea,
2. pars ceratopharyngea;

M. constrictor pharyngis inferior:

1. pars thyropharyngea,
2. pars cricopharyngea.

Musculi levatores pharyngis –

1. M. stylopharyngeus,
2. M. salpingopharyngeus,
3. M. palatopharyngeus

Musculi constrictores pharyngis 1.



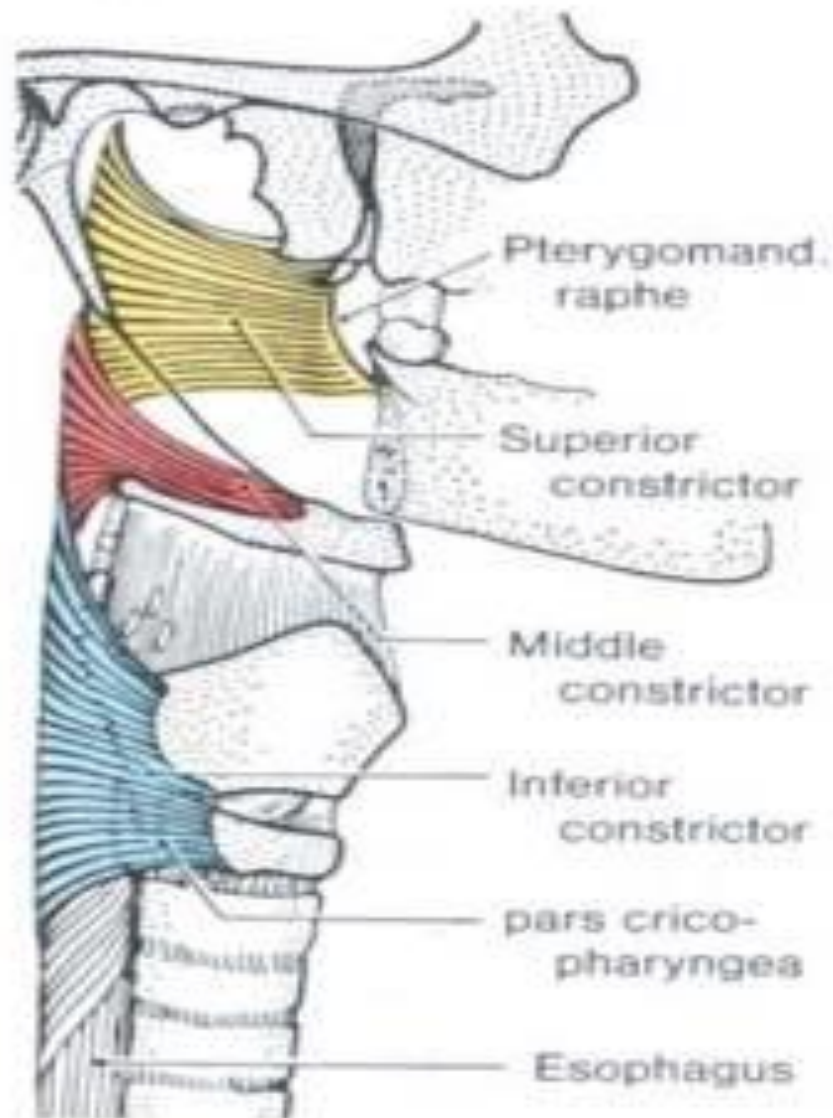

Musculi constrictores pharyngis 2.



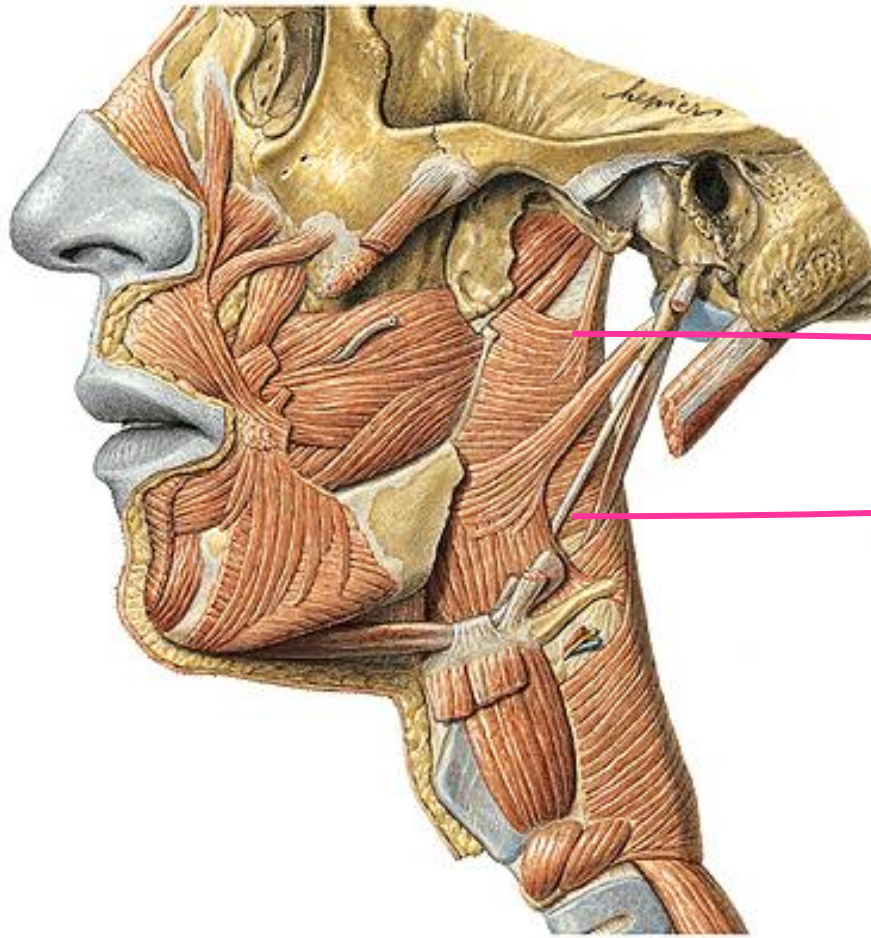

m. constrictor
pharyngis sup.

p. pterygopharyngea

p. buccopharyngea

p. mylopharyngea

p. glossopharyngea

Musculi constrictores pharyngis 3.



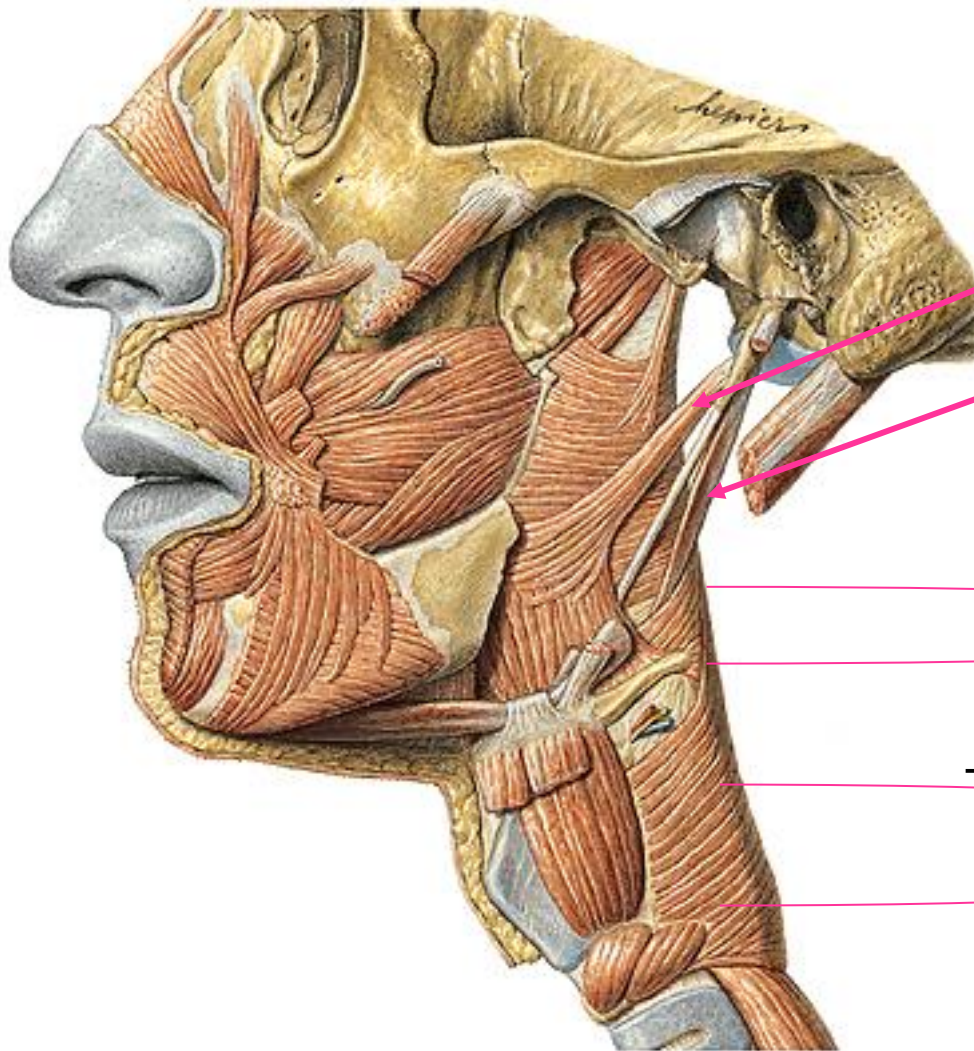

m. styloglossus

m. stylopharyngeus

m. constrictor pharyngis

medius:

p. chondropharyngea

p. ceratopharyngea

m. constrictor pharyngis inferior

m. constrictor
pharyngis inf.

Musculi levatores pharyngis

a

Muscles of Pharynx: Partially Opened Posterior View



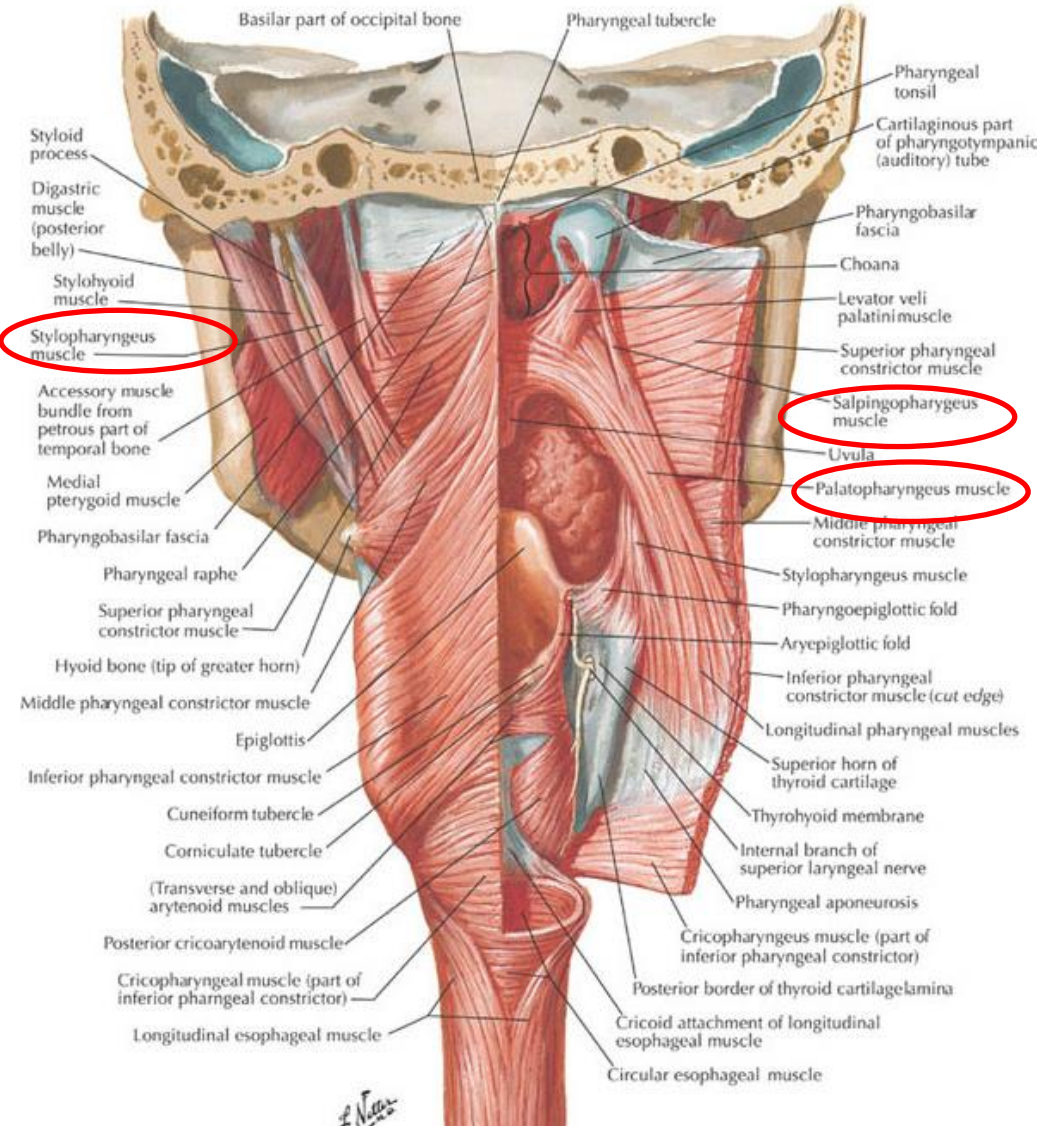

M. stylopharyngeus

M. salpingopharyngeus

M. palatopharyngeus

b

Pharynx: Opened Posterior View



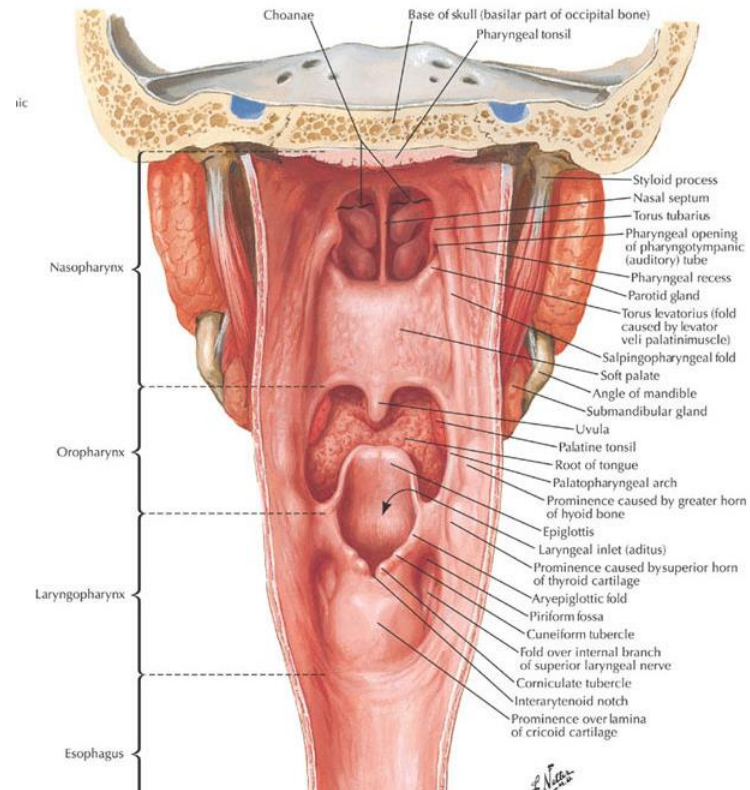

Pharyngeal muscles, posterior view

